

International Journal of Indian Medicine





International Journal of Indian Medicine



International Category Code (ICC): III III III ICC-1702

International Journal Address (IJA):

A CASE STUDY OF PILONIDAL SINUS

Chaudhari PS¹, Kalmegh M², Joshi K³, Masane M⁴

- 1- PG Scholar, Shalyatantra Department; Vidarbha Ayurvedic Mahavidyalaya, Amaravati
- 2- Guide HOD Associate Professor Shalyatantra Department, Vidarbha Ayurvedic Mahavidyalaya, Amaravati
- 3- Professor Shalyatantra Department, Vidarbha Ayurvedic Mahavidyalaya, Amaravati.
- 4- PG Scholar, Shalyatantra Department; Vidarbha Ayurvedic Mahavidyalaya, Amaravati

ABSTRACT:

Ksharsutra is an Ayurvedic parasurgical treatment used to manage Anorectal disorders, including Pilonidal Sinus. Pilonidal Sinus is a condition that mainly occurs in men, young adults, and those who do a sitting job. It involves a small hole or tunnel developing on the skin that gets filled with fluid or pus, forming an abscess or a cyst. In the treatment of Pilonidal Sinus, the Kshara Sutra is passed through the sinus' external opening to the skin, then its ends are tied together and replaced a week later. This method is considered effective, very safe, and affordable1. It is a minimal invasive procedure where only the diseased portion is treated, leaving the healthy portion untouched. It does not require hospital stay as it is a day care procedure

KEYWORDS - Pilonidal Sinus, Ksharsutra

CORRESPONDING AUTHOR:

Dr Payal S Chaudhari PG Scholar, Shalyatantra Department; Vidarbha Ayurvedic Mahavidyalaya, Amaravati

How to cite this article: Chaudhari PS, Kalmegh M, Joshi K, Masane M. A Case Study Of Pilonidal Sinus. Int J Ind Med 2024;5(1): 43-47 DOI: http://doi.org/10.55552/IJIM.2024.5107

ISSN: 2582-7634

Introduction:

INDRODUCTION:

In Greek, pilonidal sinus means "nest of hairs." It is an acquired disorder that is typically seen in men with hair. The hair follicle in the pilonidal sinus wall is never visible. Friction and vibration build up on the hair, causing it to shed. As a result, it builds up in the gluteal cleft and gets into the sweat gland aperture. The sinus track runs between the buttocks in a vertical orientation. Similar to the Sushruta Samhita, Shalyaja Nadivrana is described as having a foreign body stuck inside it, which causes constant pain and discharge because of the presence of hair, pus, necrosed tissue, etc. Thus, it is evident how similar Shalyaja Nadivrana is.

Because of this, Sushruta has developed a very special, minimally invasive treatment called Ksharsutra in Nadivrana, which not only reduces complications and recurrences but also makes early working easier. These days, excision, primary closure, and excision with reconstructive flap are the most often utilized surgical techniques for this illness; in other words, it is closed with "z" plasty. Patients must stay in the hospital for longer, nevertheless, because of the possibility of recurrence and wound infection. Thus, Ksharsutra therapy lowers inflammation and clears the infection's path, lowering the likelihood of consequences.

Case Report
Patient name: XYZ
Age: 47yrs

Date of 1st visit: 28/08/2023 **Date of recovery:** 10 /10/2023

Chief Complaints with duration:

- A small opening at sacro-coccygeal region since 3 months
- 2. Mild pain & pus discharge from the opening since 3 months
- 3. Itching at same site since 1month

H/O present illness: Patient was perfectly alright before 3 months but gradually developed above complaints all of sudden. Now he had taken analgesics for it, but didn't get relief. Therefore for further evaluation and management he came in Vidarbha Ayurveda Mahavidhyalaya and hospital, Amaravati.

Family History:

No H/O HTN, DM, TSH or any other major illness.

Addiction: Not any

Prakruti Vinischaya: Kaphpradhan pittaj

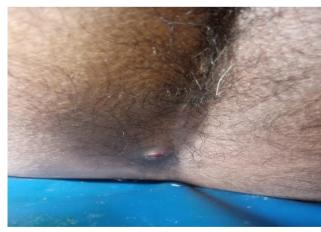

General Examination: GC - moderate

Temp – afebrile

CVS-S1 S2 normal

BP: 130/80 mmhg

ISSN: 2582-7634

Pulse: 76/min SPO2: 96%

RS: chest clear on

both side

Digestive system:

regular bowel habbit

Uro-genital system:

NAD

Local Examination:

A small sinus near sacro-coccygeal region.

Pus discharge through opening.

- Tenderness++
- Swelling mild

Cause: Aagantuj Shalyaja nadi vrana

Diagnosis: According to modern medicine – Pilonidal Sinus

Treatment:

- A) Ksharsutra application:
 - Following test like TB, HIV, HBsAg, DM should be ruled out before performing the procedure.
 - ◆AAP ◆Spinal anesthesia, the probe was inserted through opening and passed downward direction upto 5cm.
 - Another small nick opening is given on the tip of probe so as to make 1 opening and the embedded hair follicles were removed out with help of mosquito forcep.
 - So there were total 2 tracks. Again probe was inserted and above tract continued downward upto 2cm incision taken & probe removed.
 - The Ksharsutra was tied covering the entire tract for simultaneous cutting and healing.
 - The Ksharsutra was changed weekly for 14 settings. To reduce inflammation oral

antibiotics and anti- inflammatory drugs were prescribed.

b) Oral medication:

- Triphala churna- 1 tsp HS
- Sukshma Triphala 2tab TDS
- Hot sitz Bath: twice in a day

Observation:

The sinus track was punctured and healed 7 weeks apart after the track has fully healed.

The entire track was covered with the Ksharsutra, allowing for simultaneous cutting and healing.

DISCUSSION:

Ksharsutra is a medicinal caustic thread coated in alkaline medicines made from herbs, such as powdered curcurmalonga (Haridra) and latex made from udumber (Ficus rcemosa), which serves as a binding agent.

In addition to acting locally as an anti-fungal, antibacterial, and anti-inflammatory agent, this combination of medication coating on thread aids in the debridement of necrosed tissues and promotes the formation of healthy granulation tissue.

COCLUSION:

Pilonidal sinus is satisfactorily managed with this Ksharsutra treatment. In addition to curing the condition, it also reduces the likelihood of complications and recurrences and, in a short amount of time, allows the patient to return to ork and engage in regular social activities. When it comes to treatment costs, this therapy is good.

ISSN: 2582-7634

Treatment procedure

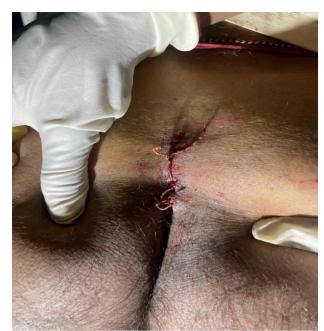

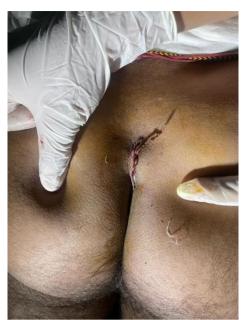

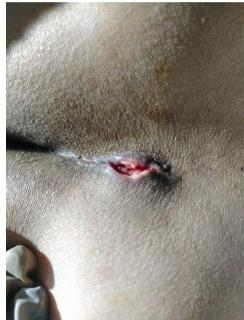

Case report USSN: 2582 - 7634

International Journal of Indian Medicine, 2024; 5(1):43-47

REFERENCES:

- 1. Dr. S. Das published Soman Das's brief surgical text book in 2006; page number: 1099.
- 2. Baily and Love's Short Practice of Surgery, published by Holder Arnold London, 24th edition 2004, pages no. 249, 250, edited by R.C.G. Russell, Normans, William Christofer J K.
- 3. Nidana Sthana chapter 17, shloka 14 (page no. 348), and Chikitsa Sthana chapter 17, shloka 29–33 (page no. 101) are the first reprints of Kaviraj Ambikadatt Shastri, Maharshi-Sushruta's, and Sushrut Samhita Ayurveda-Tatta Sandipika, Chaukhamba Publications, publisher, New Delhi.

ISSN: 2582-7634

Source of Support: None declared

Conflict of interest: Nil

© 2024 IJIM (International Journal of Indian Medicine) |
An Official Publication of ARCA- AYURVEDA RESEARCH & CAREER ACADEMY

Website: www.ijim.co.in Email: ijimjournal1@gmail.com